Encrusted Urinary Stents: Evaluation and Endourologic Management

BRIAN A. VANDERBRINK, M.D., ARDESHIR R. RASTINEHAD, D.O., MICHAEL C. OST, M.D., and ARTHUR D. SMITH, M.D.

ABSTRACT

Ureteral stents and nephrostomy tubes have been used extensively in urology. Attendant to their use are their associated morbidities, such as pain, infection, and encrustation. We review the literature on the subject of the encrusted stents and drainage catheters, discuss the risk factors for encrustation, and describe the endourologic evaluation and management of these encrusted and retained urinary drainage devices. A variety of factors contribute to the rate at which this process occurs, including the material of the stent or catheter, urine composition, and duration of use. The risk of stent encrustation is increased in patients with a history of urolithiasis and with progressively longer indwelling times. Novel stent designs incorporating antimicrobial eluting stents and stents with enzymes to degrade urinary oxalate have shown promise in vitro to minimize stent morbidity. Imaging plays a pivotal role in determining the appropriate surgical management of the encrusted and retained stent. In cases in which encrustation is minimal, extracorporeal shock wave lithotripsy has been used with high success rate. Calcifications along the ureteral component of the stent can be treated with retrograde ureteroscopy and laser lithotripsy while the percutaneous route is the preferred primary approach when stone size is greater than 2 cm and/or if there is associated significant encrustation on the proximal ureteral end of the stent. It is not unusual to need multiple sessions to successfully render the patient stent and stone free, depending on which modalities are used. A computerized tracking system for patients with indwelling ureteral stents has been advocated to reduce the number of "forgotten" stents. Finally, it is of paramount importance that the treating urologist communicates clearly to the patient the presence of any internal urologic stents, the temporary intent of their use, risks with prolonged indwelling times, and the need for appropriate follow-up to avoid complications of encrustation.

INTRODUCTION

ENCRUSTATION is a clinical problem occurring with indwelling urinary drainage devices both external and internal. The chemical constituents of the urine combine with the tubing to form a matrix on which further calcification occurs; the end result is encrustation (Fig. 1). A variety of factors contribute to the rate at which this process occurs, including the material of the stent or catheter, urine composition, and duration of contact of the drain with urine. This phenomenon can be observed with urethral catheters, suprapubic and nephrostomy tubes, and ureteral stents.

Ureteral stents have been used extensively in urology since their first description in 1967.¹ Their main application is toward preventing or managing obstruction within the urinary tract secondary to a variety of causes: Calculus disease, malignancy, and edema after reconstructive surgeries. Attendant to their use are their associated morbidities, such as pain, infection, and encrustation.² The encrusted stent has many names throughout the literature: The retained stent, "forgotten stent," and overlooked stent.^{3,4} The forgotten stent may be asymptomatic and "remembered" only when its presence is incidentally revealed by abdominal imaging. Conversely, a patient with ureteral obstruction from an encrusted stent can present with life-threatening urosepsis, which may be lethal in some cases.⁵

We conducted a nonstructured review of the English literature published before 2007 using the Internet search databases including PubMed[®] or Ovid Medline.[®] A combination of the

Department of Urology, North Shore Long Island Jewish Health Care System, New Hyde Park, New York.

VANDERBRINK ET AL.

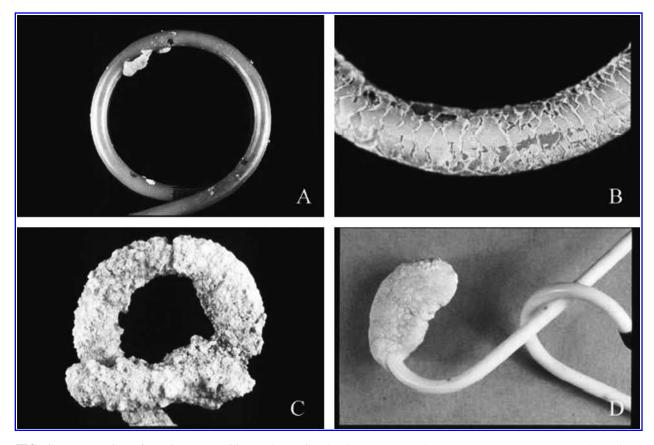

FIG. 1. Encrustation of varying composition and severity develops on ureteral stents. (From Roupret M, et al. Urology 2005;66:246–251.)

search words "ureteral stent" or "nephrostomy" or "urinary drain" and "encrustation" or "retained" were typed into these databases. Clinical case reports and case series, as well as investigative basic science publications, served as the basis of this review.

This manuscript is intended to review the literature on the subject of the encrusted stents and drainage catheters, discuss the risk factors for encrustation, and describe the endourologic evaluation and management of these encrusted and retained urinary drainage devices.

RISK FACTORS FOR ENCRUSTATION

While no formal consensus exists as to the maximum indwelling time for internal ureteral stents, previous studies have shown increasing rates of encrustation with increasing indwelling time. El-Faqih and colleagues,⁶ in a series of 290 stone patients with 141 stents retrieved and examined, discovered that encrustation occurred in 9.2% of the stents retrieved before 6 weeks, 47.5% when stents were indwelling for 6 to 12 weeks, and rose to 76.3% when stents were indwelling longer than 12 weeks. Clinical obstruction, however, as evidenced by urography or isotope studies, was recorded in only 5% of the patient population and was absent with indwelling periods of less than 6 weeks. Most case reports and patient series of encrusted stents consistently show that the stent had been in place for more than 3 months.

There are conflicting reports about whether the composition of the stent is a factor in the degree of encrustation. *In vitro* studies have shown that hydrophilic-coated polyurethane stents encrust faster and to a larger extent than silicone or nonhydrophilic-coated polyurethane stents.⁷ The hydrophilic coating is used to reduce the coefficient of friction of the stent during endourologic placement; however, this same hydrogel coating is permeable to inorganic salts and may account for the enhanced risk of encrustation. In a separate study, however, Wollin and coworkers⁸ demonstrated that stent type and duration of insertion did not correlate significantly with the amount of encrustation observed from stents retrieved from humans after 11 to 17 days.

A history of urolithiasis also predisposes to development of encrustations. In a clinical study of 40 patients, Robert and colleagues⁹ found that patients with a history of urolithiasis had a nearly three times increased risk of encrustation of ureteral stents compared to non-stone-formers. Formation of encrustations is also dependent on both the urinary constituents and bacterial colonization.¹⁰ When in contact with urine, the stents are rapidly covered by a bacterial biofilm and with continued growth can lead to obstruction of the



FIG. 2. Scanning electron microscopy of a polyurethane ureteral stent after use demonstrates biofilm and surface irregularities from encrustations.

urine flow and possibly urinary tract sepsis⁸ (Fig. 2). In the presence of urease-producing organisms, especially *Proteus* species, hydrolysis of urea occurs, and the corresponding elevation of pH induces the deposition of calcium and magnesium phosphate crystals along this biofilm. In noninfected urine, the encrustations often result from accumulation of calcium oxalate on the surface.¹¹

An additional risk factor for stent encrustation can be pregnancy (Table 1). Pregnancy is accompanied by a number of physiologic changes to the urinary tract that may predispose the gravid woman with an indwelling urinary drain to encrustation. Important metabolic changes during pregnancy include an absorptive calciuria from placental production of 1,25-dihydroxyvitamin D₃ and a resultant decrease in parathyroid hormone secretion.¹² Further, the increase in the glomerular filtration rate during pregnancy increases the filtered load of calcium. Hyperuricosuria and an increased filtered load of sodium are also observed in pregnant women; however, the observed increases in urinary output and urinary inhibitors excreted during pregnancy may mitigate these risk factors.¹³

While the incidence of symptomatic urolithiasis is similar in nonpregnant and pregnant women, reports of rapid ureteral stent and nephrostomy tube encrustation exist in pregnant women. Kavoussi and associates¹⁴ reported nephrostomy tube encrustation as early as 2 weeks after placement in a series of pregnant women who needed urgent decompression of the kidney.¹ The investigators in that study advocated that, because of the risk of calcification with ensuing obstruction, stents should be changed every 6 to 8 weeks.

EVALUATION OF ENCRUSTED STENT AND SELECTION OF EXTRACTION TECHNIQUE

Imaging plays a pivotal role in evaluating the patient and determining the appropriate surgical management of the encrusted and retained stent (Table 2). The principal chemical composition of the encrustation surrounding the stent is typically calcium based, and a plain film, such as of kidneys, ureters, and bladder, should suffice to assess the degree of encrustation along with any associated stone burdens on the proximal or distal coils (Fig. 3). Quantifying the stone burden associated with encrustation by multiplying the width of encrustation around the stent times the length expressed in millimeters squared (mm²) or direct measurement can have some prognostic significance. Some investigators have suggested that a severe stone burden (> 400 mm²) or calcifications > 3 mm over one-third of the stent are more likely to necessitate a multimodal or percutaneous therapeutic approach to render the patient stone free.15-17

CT or ultrasonography can also help assess stone burden, especially in the uric acid stone former when the stones are radiolucent and the extent possibly underestimated by plain radiography (Fig. 4). If the stone burden is large, assessment of differential renal function with radionucleotide studies is prudent. This test serves a two-fold purpose: To determine preprocedural renal function in what may be potentially a litigious situation and to evaluate the function of the affected renal unit. A poorly functioning kidney with significant stone burden may be better suited for a nephrectomy rather than multiple procedures to eliminate all stones. Case series, however, have reported significant recovery of renal function after endourologic management of severely encrusted ureteral stonts.¹⁸

If there is no encrustation visible on plain radiography, removal of the stent in a retrograde fashion may be attempted. Ideally, fluoroscopy should be available to see if there is uncoiling of the proximal curl during removal, because this may be a site of resistance. If there is any resistance or if the patient complains of significant pain during attempts at cystoscopic removal, one should stop immediately, because the risk of stent fracture or ureteral injury cannot be ignored.

At times it may be possible to remove the stent outside the urethral meatus before meeting resistance. If this occurs, a guidewire can be passed retrograde through the lumen of the stent in an attempt to determine its patency or to straighten the proximal curl. If these measures prove unsuccessful, then a procedure to address likely encrustation of the proximal curls will be necessary. In cases in which encrustation is minimal, extracorporeal shock wave lithotripsy (SWL) has been used with a high success rate.^{19–22} After adequate treatment, repeat cys-

TABLE 1. RISK FACTORS FOR URINARY STENT ENCRUSTATION

Increasing indwelling time Stent composition Bacterial colonization Biofilm on stent History of urolithiasis Pregnancy

Table 2.	SEQUENCE OF EVALUATION OF PRESUMED
	Encrusted Urinary Stent

Patient history

(Reason for initial stent placement, length of time stent has been in place)

Imaging

(Plain film initially and CT if necessary, depending on stone burden and history of uric acid stone)

Cystoscopic removal under fluoroscopy if no encrustation seen on imaging

- If no success, can consider shockwave lithotripsy along stent for minimal encrustation
- If encrustation of ureteral stent is significant on imaging: Ureteroscopy for encrustation along distal end of stent Antegrade nephroscopy for proximal coil/proximal ureteral encrustation

toscopy can be performed and retrieval of the stent attempted in the same setting.

Significant stone encrustation of the vesical portion of the stent can be addressed by performing transurethral cystolitholapaxy using either laser, electrohydraulic, or pneumatic lithotripsy. Calcifications along the ureteral component of the stent can be managed with retrograde ureteroscopy and laser lithotripsy.^{23,24} In certain cases, it can be difficult for the ureter to accommodate both the ureteroscope and stent. When this occurs, placing a new ureteral stent alongside the encrusted stent, waiting for the ureter to

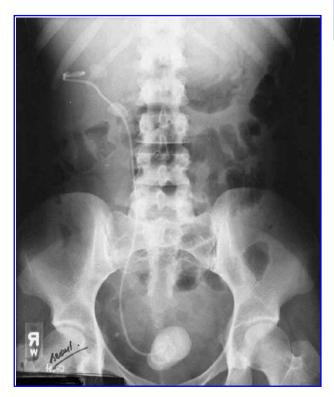

FIG. 3. Plain radiograph shows a retained ureteral stent and bladder stones. (From Lam JS, et al. J Endourol 2002;16: 733–741.)

b

a

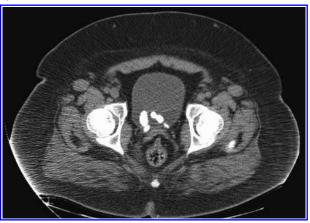

FIG. 4. CT (**a**, **b**) demonstrates the proximal and distal ends of a completely encrusted stent from a patient whose severity of encrustation was significantly underestimated by plain radiography. Stone composition on the stent was uric acid.

passively dilate, and performing interval ureteroscopy may be beneficial.²⁵ Some investigators have reported high success rates in managing calcified stents using endourologic techniques in a single anesthetic setting^{24,26,27}; however, it is not unusual to need multiple sessions to successfully render the patient stent and stone free, depending on which modalities are used.^{15,17,28}

Antegrade nephroscopy and ureteroscopy can also serve as alternative means to access the proximal collecting system to perform lithotripsy on calcified ureteral stents.¹⁶ The percutaneous route, as with uncomplicated nephrolithiasis, is the preferred primary approach when stone size is greater than 2 cm and/or if there is associated significant encrustation on the proximal ureteral end of the stent.^{17,18,28} In the case of simultaneous large proximal and distal encrustations, the issue of which encrusted end to address first, proximal or distal, is a matter of preference and severity of stone burden. However, managing the lower coil first transurethrally, placing a ureteral catheter retrograde, and repositioning the patient to the prone position to obtain percutaneous access to manage the upper coil is an efficient and logical approach.

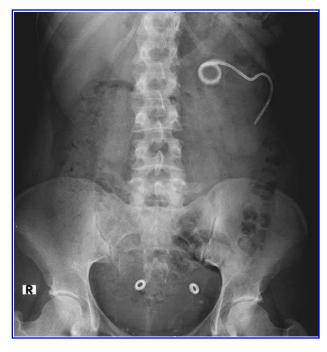

FIG. 5. Calcified nephrostomy is seen in a woman who had it placed for symptomatic nephrolithiasis during pregnancy.

An alternative nonsurgical option to managing the encrustation is the instillation of chemolytic agents via a nephrostomy tube. Case reports using hemiacidrin and Suby G solution to dissolve associated stones and encrustation, followed by successful cystoscopic retrieval of the stent, have been described.^{29,30} These agents should be reserved for extreme cases, given their irritating effects on the lower urinary tract and the need for close monitoring secondary to potential electrolyte imbalances from systemic absorption.

EVALUATION AND MANAGEMENT OF AN ENCRUSTED AND RETAINED NEPHROSTOMY TUBE

Percutaneous nephrostomy and suprapubic tubes are also subject to the same complication of encrustation as ureteral stents with prolonged indwelling times precluding their removal (Fig. 5). Several reports in the literature detail the inability to remove the nephrostomy tubes and their respective management.^{31–35} The type of drainage catheter can affect the cause of the entrapment. A common finding with a retained Malecot nephrostomy tube is that the flange of the Malecot catheter can become anchored to the urothelium by tissue bridges or adhesions. This can be caused by either prolonged use or from an unusual complication—perforation of the renal pelvis from the Malecot nephrostomy tube and the resulting inflammatory response to the injury to the renal pelvis entrapping the flange within the renal sinus (Fig. 6).

Tasca and Cacciola³¹ describe an entrapped nephrostomy tube in a 61-year-old woman in whom a nephrostomy tract was created alongside the Malecot catheter and the overgrown tis-

sue bridging the wings of the tube were incised with an urethrotome.³¹ In a similar fashion, Koolpe and Lord³² described the dilation of an eccentric nephrostomy tract alongside the existing nephrostomy tube with lysis of calcifications and tissue bridges using nephroscopy.

Less invasive methods have been described using the tube as the conduit for passing instruments. Bellman and colleagues³³ reported a novel method of managing a retained nephrostomy tube that had been in place for a 9-week period for bacillus Calmette-Guérin instillation.³³ The investigators passed a stone-grasping forceps through the Malecot under fluoroscopic guidance to straighten the flanges and applied electrocautery to incise tissue enabling easy removal (Fig. 7). Sardina and coworkers³⁴ described a similar minimally invasive approach by placing a 9F pediatric cystoscope through the lumen and using a Bugbee electrode to incise a tissue bridge in three patients.

Once again during the evaluation, imaging helps to determine the extent of calcification and the operative approach. Large stone burdens on the proximal end of the nephrostomy tube may necessitate SWL, ureteroscopic lithotripsy, percutaneous nephrolithotomy, or a combined approach. Percutaneous

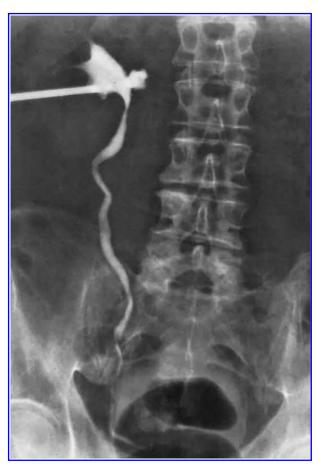

FIG. 6. Malecot nephrostomy tube was placed with unrecognized renal pelvis perforation. Attempts to remove it were met with resistance, and the incorrect positioning revealed with nephrostography. The tube was removed percutaneously after elimination of the adhesions from the tube and the renal sinus.

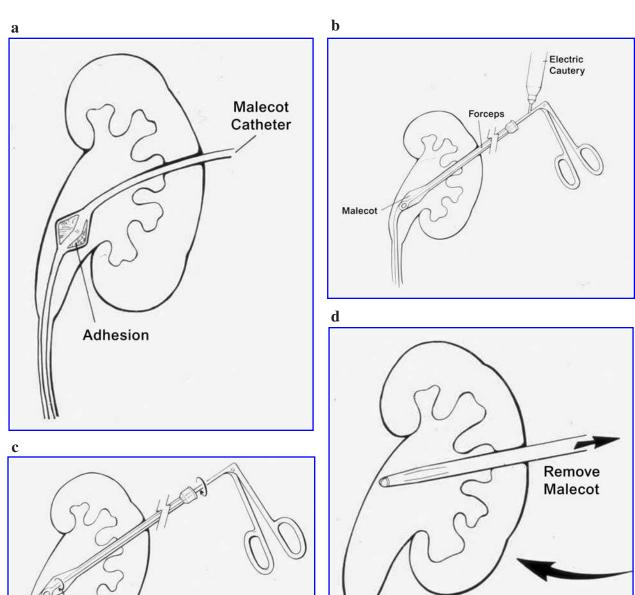

FIG. 7. Nephrostomy tube removal is diagrammed. Malecot tip of the nephrostomy tube is entrapped in the renal pelvis by adhesions (**a**). Stone-grasping forceps straighten Malecot flanges and position for incision of tissue with electrocautery (**b**). Forceps are rotated in both directions to free the nephrostomy tube (**c**). Catheter is removed (**d**). (From Bellman GC et al. *J Endourol* 1994; 8:115–117.)

access through an adjacent calix may be necessary to perform lithotripsy on the calcified portion of the nephrostomy tube to allow for removal. Intraluminal pneumatic lithotripsy within the encrusted nephrostomy tube under fluoroscopic guidance in concert with ureteroscopic lithotripsy has been described to straighten and remove a nephrostomy tube.³⁵

Twist to Break Adhesions

PREVENTION OF ENCRUSTATION

The combination of potential significant morbidity associated with neglected internal stents and the increased mobility of our society and patients has provided the impetus for the pursuit of novel methods to limit such complications (Table 3). A

TABLE 3. PREVENTION OF URINARY STENT ENCRUSTATION	Table 3.	Prevention	OF URIN	ARY STENT	ENCRUSTATIC
---	----------	------------	---------	-----------	-------------

- Educating patient about temporary nature of and need for follow-up/maintenance of internal ureteral stent/ nephrostomy tube
- Frequent stent/nephrostomy tube exchange in pregnant population with existing stent/nephrostomy tube
- Exteriorized ureteral stents connected to a urethral catheter after urteroscopy in presumably noncompliant patients Biodegradable stent

computerized tracking system for patients with indwelling ureteral stents has been advocated to reduce the number of forgotten stents.^{36,37} Ather and associates³⁶ noted the incidence of long-term indwelling stents decreased from 12.5% to 1.2% with the use of a software program that alerted the urologist that the stent needed to be addressed.

Altering the manner in which ureteral drainage is achieved is another way to reduce the number of patients lost to followup. Mydlo and colleagues³⁸ used straight ureteral stents exteriorized through the urethral meatus and connected to a urethral catheter after ureteroscopy in presumably noncompliant patients. In this study, all patients with straight ureteral stents returned for follow-up, whereas only 45% of those with internal stents did. Of course this increased compliance comes at the expense of the added morbidity of an exteriorized stent and catheter.

Investigators have recently developed a novel method to specifically target the chemical reaction that results in calcium deposition. Watterson and colleagues³⁹ coated circular silicone disks with an oxalate-degrading enzyme and implanted these disks in a rabbit model for 30 days. There was a 21% and 40% reduction in dry weight of encrustation and calcium within the encrustation, respectively, in the experimental group compared with the control group. The same laboratory evaluated the use of a triclosan eluting stent in a rabbit model to decrease bacterial growth in urine and lower bacterial deposition on the device with the hypothesis of less stent encrustation resulting.⁴⁰

Triclosan is a potent, broad-spectrum antimicrobial and antiinflammatory agent. In a rabbit model, Cadieux and coworkers⁴⁰ isolated urine from the triclosan group and discovered that it contained significantly fewer *Proteus* organisms than controls. Although there was no significant difference in stent encrustation among the groups after 7 days, bladders harvested from the triclosan group demonstrated significantly less inflammation on histopathology. Much like drug-eluting cardiac stents have demonstrated improved outcomes compared with non–drug-eluting stents for the management of coronary artery disease,⁴¹ the drug-eluting ureteral stent may well follow the same clinical course; however, its use remains experimental at the present time.

Additional attempts to eliminate or reduce encrustation of urinary drainage devices have been pursued using a variety of techniques. Hyaluronic acid, heparin, and pentosanpolysulfate are types of glycosaminoglycans, which are compounds that are extremely potent inhibitors of nucleation, crystal growth, and aggregation.^{42–44} Glycosaminoglycan-coated stents and catheters have demonstrated increased resistance to encrustations in experimental studies.^{45,46} In *in vitro* demonstrations,

other methods to reduce encrustations in urinary catheters include electrified catheters,⁴⁷ inflation of balloon retention devices with triclosan,⁴⁸ intermittent rather than continuous drainage through the catheter,⁴⁹ and irrigations with Suby G solution. ⁵⁰

Absorbable and biodegradable ureteral stents have been proposed as the ideal way to accomplish temporary drainage without the need for removal or follow-up.⁵¹ Unfortunately, these stents have not been without problems. In a phase II multi-institutional clinical trial of a temporary biodegradable ureteral drainage stent, 4.5% of patients had a severe adverse event related to the stent resulting from stent **migration of** problems with stent fragment passage.⁵² Fortunately, all patients were treated endoscopically with no adverse sequelae. Nonuniform and incomplete dissolution are technical hurdles still needing to be overcome before widespread applicability of this technology.

Finally, it is important that the treating urologist communicates clearly to the patient the presence of any internal urologic stents, the temporary intent of their use, risks with prolonged indwelling times, and the need for appropriate follow-up. While external draining catheters, such as nephrostomy or suprapubic tubes, are not hidden, these patients must also be educated about the need for regular maintenance and follow-up if they are to be kept *in situ* for prolonged periods. Unfortunately, with all of these precautions exercised, stenting and draining of the urinary tract will continue to be an essential part of the practice of urology and until an improved way to accomplish this task evolves, there will be patients who will inevitably encounter complications from their use.

REFERENCES

- Zimskind PD, Fetter TR, Wilkerson JL. Clinical use of long-term indwelling silicone rubber ureteral splints inserted cystoscopically. J Urol 1967;97:840–844.
- Saltzman B. Ureteral stents. Indications, variations, and complications. Urol Clin North Am 1988;15:481–491.
- Monga M, Klein E, Castañeda-Zúñiga WR, Thomas R. The forgotten indwelling ureteral stent: A urological dilemma. J Urol 1995;153:1817–1819.
- Persky L, Lockhart JJ, Karp R, Helal M, Hakki S. The overlooked, retained Double J stent. Urology 1990;36:519–521.
- Singh V, Srinivastava A, Kapoor R, Kumar A. Can the complicated forgotten indwelling ureteric stents be lethal? Int Urol Nephrol 2005;37:541–546.
- el-Faqih SR, Shamsuddin AB, Chakrabarti A, Atassi R, Kardar AH, Osman MK, Husain I. Polyurethane internal ureteral stents in treatment of stone patients: Morbidity related to indwelling times. J Urol 1991;146:1487–1491.
- Tunney MM, Keane PF, Jones DS, Gorman SP. Comparative assessment of ureteral stent biomaterial encrustation. Biomaterials 1996;17:1541–1546.
- Wollin TA, Tieszer C, Riddell JV, Denstedt JD, Reid G. Bacterial biofilm formation, encrustation, and antibiotic adsorption to ureteral stents indwelling in humans. J Endourol 1998;12:101–111.
- Robert M, Boularan AM, El Sandid M, Grasset D. Double-J ureteric stent encrustations: Clinical study on crystal formation on polyurethane stents. Urol Int 1997;58:100–104.
- Ramsay JW, Crocker RP, Ball AJ, Jones S, Payne SR, Levison DA, Whitfield HN. Urothelial reaction to ureteric intubation. A clinical study. Br J Urol 1987;60:504–505.

- 11. Reid G, Davidson R, Denstedt JD. XPS, SEM and EDX analysis of conditioning film deposition on ureteral stents. Surf Interface Anal 1994;21:581–586.
- Gertner JM, Coutan DR, Kliger AS, Mallette LE, Ravin N, Broadus AE. Pregnancy as state of physiologic absorptive hypercalciuria. Am J Med 1986;81:451–456.
- Maikranz P, Coe FL, Parks J, Lindheimer MD. Nephrolithiasis in pregnancy. Am J Kidney Dis 1987;9:354–358.
- Kavoussi LR, Albala DM, Basler JW, Apte S, Clayman RV. Percutaneous management of urolithiasis during pregnancy. J Urol 1992;148:1069–1071.
- Singh I, Gupta NP, Hemal AK, Aron M, Seth A, Dogra PN. Severely encrusted polyurethane ureteral stents: Management and analysis of potential risk factors. Urology 2001;58:526–531.
- Somers WJ. Management of forgotten or retained indwelling ureteral stents. Urology 1996;47:431–435.
- Borboroglu PG, Kane CJ. Current management of severely encrusted ureteral stents with a large associated stone burden. J Urol 2000;164:648–650.
- Mohan-Pillai K, Keeley FX Jr, Moussa SA, Smith G, Tolley DA. Endourological management of severely encrusted ureteral stents. J Endourol 1999;13:377–379.
- Smet G, Vandeursen H, Baert L. Extracorporeal shock wave lithotripsy for calcified ureteral catheter. Urol Int 1991;46:211–212.
- Cass AS, Kavaney PB, Smith CL. Multiple cystine stone formations on an indwelling ureteral stent treated by extracorporeal shock wave lithotripsy. J Urol 1992;147:1076–1078.
- Lupu AN, Fuch GJ, Chaussy CG. Calcification of ureteral stent treated by extracorporeal shock wave lithotripsy. J Urol 1986; 136:1297–1298.
- Flam TA, Brochard M, Zerbib M, Debre B, Steg A. Extracorporeal shock-wave lithotripsy to remove calcified ureteral stents. Urology 1990;36:164–165.
- Killeen KP, Bihrle W III. Ureteroscopic removal of retained ureteral Double-J stents. Urology 1990;35:354–359.
- Bukkapatnam R, Seigne J, Helal M. 1-step removal of encrusted retained ureteral stents. J Urol 2003;170:1111–1114.
- Hubert KC, Palmer JS. Passive dilation by ureteral stenting before ureteroscopy: Eliminating the need for active dilation. J Urol 2005; 174:1079–1080.
- Teichman JM, Lackner JE, Leveillee J, Hulbert JC. Total endoscopic management of the encrusted ureteral stent under a single anesthesia. Can J Urol 1997;4:456–459.
- Lam JS, Gupta M. Tips and tricks for the management of retained ureteral stents. J Endourol 2002;16:733–741.
- LeRoy AJ, Williams HJ Jr, Segura JW, Patterson DE, Benson RC Jr. Indwelling ureteral stents: Percutaneous management of complications. Radiology 1986;158:219–222.
- Abber JC, Kahn RI. Pyelonephritis from severe incrustations on silicone ureteral stents: Management. J Urol 1983;130:763–764.
- Schulze KA, Wettlaufer JN, Oldani G. Encrustation and stone formation. Complication of indwelling ureteral stents. Urology 1985; 25:616–619.
- Tasca A, Cacciola A. Mini-invasive management of a rare complication of percutaneous stone treatment: Entrapped nephrostomy tube. Urol Int 2004;72:165–167.
- Koolpe HA, Lord B. Eccentric nephroscopy for the incarcerated nephrostomy. Urol Radiol 1990;12:96–98.
- Bellman GC, Pardalidas N, Smith AD. Endourologic management of retained surgical drains and nephrostomy tubes. J Endourol 1994;8:115–117.
- Sardina JI, Bolton DM, Stoller ML. Entrapped Malecot nephrostomy tube: Etiology and management. J Urol 1995;153:1882–1883.
- Canby-Hagino ED, Caballero RD, Harmon WJ. Intraluminal pneumatic lithotripsy for the removal of encrusted urinary catheters. J Urol 1999;162:2058–2060.

- Ather MH, Talati J, Biyabani R. Physician responsibility for removal of implants: The case for a computerized program for tracking overdue double-J stents. Tech Urol 2000;6:189–192.
- McCahy PJ, Ramsden PD. A computerized ureteric stent retrieval system. Br J Urol 1996;77:147–148.
- Mydlo JH, Streater S. The applicability of using straight ureteral stents for the treatment of ureteral stones in presumably non-compliant patients. Urol Int 2001;66:201–204.
- Watterson JD, Cadieux PA, Beiko DT, et al. Oxalate-degrading enzymes from Oxalobacter formigenes: A novel device coating to reduce urinary tract biomaterial-related encrustation. J Endourol 2003;17:269–274.
- Cadieux PA, Chew BH, Knudsen BE, Dejong K, Rowe E, Reid G, Denstedt JD. Triclosan loaded ureteral stents decrease proteus mirabilis 296 infection in a rabbit urinary tract infection model. J Urol 2006;175:2331–2335.
- Morice MC, Serruys PW, Sousa JE, et al. A randomized comparison of a sirolimus-eluting stent with a standard stent for coronary revascularization. N Engl J Med 2002;346:1773–1780.
- Kitamura T, Zerwekh JE, Pak CY. Partial biochemical and physicochemical characterization of organic macromolecules in urine from patients with renal stones and control subjects. Kidney Int 1982;21:379–386.
- Leal JJ, Finlayson B. Absorption of naturally occurring polymers onto calcium oxalate crystal surfaces. Invest Urol 1977;14:278–283.
- Robertson WG, Peacock M, Nordin BE. Inhibitors of the growth and aggregation of calcium oxalate crystals in vitro. Clin Chim Acta 1973;43:31–37.
- Tenke P, Riedl CR, Jones GL, Williams GJ, Stickler D, Nagy E. Bacterial biofilm formation on urologic devices and heparin coating as preventive strategy. Int J Antimicrob Agents 2004;23:S67–S74.
- Zupkas P, Parsons CL, Percival C, Monga M. Pentosanpolysulfate coating of silicone reduces encrustation. J Endourol 2000;14:483– 488.
- Chakravarti A, Gangodawila S, Long MJ, Morris NS, Blacklock AR, Stickler DJ. An electrified catheter to resist encrustation by Proteus mirabilis biofilm. J Urol 2005;174:1129–1132.
- Sticker DJ, Jones GL, Russell AD. Control of encrustation and blockage of Foley catheters. Lancet 2003;361:1435–1437.
- 49. Sabbuba NA, Stickler DJ, Long MJ, Dong Z, Short TD, Feneley RJ. Does the valve regulated release of urine from the bladder decrease encrustation and blockage of indwelling catheters by crystalline proteus mirabilis biofilms? J Urol 2005;173:262–266.
- Getliffe KA. The use of bladder wash-outs to reduce urinary catheter encrustation. Br J Urol 1994;73:696–700.
- Auge BK, Ferraro RF, Madenjian AR, Preminger GM. Evaluation of a dissolvable ureteral drainage stent in a Swine model. J Urol 2002;168:808–812.
- Lingeman JE, Preminger GM, Berger Y, et al. Use of a temporary ureteral drainage stent after uncomplicated ureteroscopy: Results from a phase II clinical trial. J Urol 2003;169:1682–1688.

Address reprint requests to: Arthur D. Smith, M.D. Department of Urology North Shore LIJ Health System New Hyde Park, NY 11040

E-mail: asmith@lij.edu

ABBREVIATIONS USED

CT = computed tomography

SWL = shockwave lithotripsy

This article has been cited by:

- 1. Alexander L. Nesbitt, David B. Sillar, Edward R. Latif. 2015. Ureteric stent left in situ for 27 years. *ANZ Journal of Surgery* n/a-n/a. [CrossRef]
- Pais Vernon M. Jr., Chew Ben, Shaw Ojas, Hyams Elias S., Matlaga Brian, Venkatesh Ramakrishna, Page Jay, Paterson Ryan F., Arsovska Olga, Kurtz Michael, Eisner Brian H.. 2014. Percutaneous Nephrolithotomy for Removal of Encrusted Ureteral Stents: A Multicenter Study. *Journal of Endourology* 28:10, 1188-1191. [Abstract] [Full Text HTML] [Full Text PDF] [Full Text PDF] with Links]
- Sanne Mertens, Antoine GM Zeegers, Peter A Wertheimer, Tadek R Hendriksz, Eric FH van Bommel. 2014. Efficacy and complications of urinary drainage procedures in idiopathic retroperitoneal fibrosis complicated by extrinsic ureteral obstruction. *International Journal of Urology* 21:10.1111/iju.2014.21.issue-3, 283-288. [CrossRef]
- 4. Eduardo Moran Pascua. 2013. Forgotten Stents, Unforgettable Patients. Nephro-Urology Monthly 5, 928-929. [CrossRef]
- 5. Kiki Mistry, Pallavi Pal, Sudhanshu Chitale. 2013. A Simple Two-stage "Bailout" Technique for the Removal of an Unyielding Ureteric Stent. *Urology* 82, 242-244. [CrossRef]
- 6. Ahmet Ali Sancaktutar, Şenol Adanur, Berkan Reşorlu, Abdülkadir Tepeler, Tevfik Ziypak, Haluk Söylemez, Murat Atar, Yaşar Bozkurt, Necmettin Penbegül, Adnan Tüfek, Sevgi Yavuz. 2013. The Forgotten Ureteral Stent in Children: From Diagnosis to Treatment. *The Journal of Urology* 189, 1054-1060. [CrossRef]
- 7. H.B. Joshi. 2012. Ureteric stents: Overview of current practices and problems. *British Journal of Medical and Surgical Urology* 5, S3-S10. [CrossRef]
- 8. Yakup Bostanci, Ender Ozden, Fatih Atac, Yarkin Kamil Yakupoglu, Ali Faik Yilmaz, Saban Sarikaya. 2012. Single session removal of forgotten encrusted ureteral stents: combined endourological approach. Urological Research 40, 523-529. [CrossRef]
- 9. Y. Dakkak, A. Janane, T. Ould-Ismail, M. Ghadouane, A. Ameur, M. Abbar. 2012. Management of encrusted ureteral stents. *African Journal of Urology* 18, 131-134. [CrossRef]
- 10. Ahmet Ali Sancaktutar, Haluk Söylemez, Yasar Bozkurt, Necmettin Penbegül, Murat Atar. 2012. Treatment of forgotten ureteral stents: how much does it really cost? A cost-effectiveness study in 27 patients. *Urological Research* 40, 317-325. [CrossRef]
- Hrishikesh Joshi. 2012. Re: Ureteral Stent Encrustation, Incrustation, and Coloring: Morbidity Related to Indwelling Times. Journal of Endourology 26:7, 924-925. [Citation] [Full Text HTML] [Full Text PDF] [Full Text PDF with Links]
- Evangelos Liatsikos, Panagiotis Kallidonis, Dimitrios Karnabatidis, Theodoros PetsasLong-Term Stenting of the Ureter 772-782. [CrossRef]
- 13. Brian M. Benway, Sam B. BhayaniLower Urinary Tract Calculi 2521-2530.e4. [CrossRef]
- 14. D.J. SticklerSurface coatings in urology 304-335. [CrossRef]
- 15. Carlos E. Méndez-Probst, Hassan Razvi, John D. DenstedtFundamentals of Instrumentation and Urinary Tract Drainage 177-191.e4. [CrossRef]
- Aaron D. Benson, Eric R. Taylor, Bradley F. Schwartz. 2011. Metal Ureteral Stent for Benign and Malignant Ureteral Obstruction. The Journal of Urology 185, 2217-2222. [CrossRef]
- 17. John W. Weedin, Michael Coburn, Richard E. Link. 2011. The Impact of Proximal Stone Burden on the Management of Encrusted and Retained Ureteral Stents. *The Journal of Urology* 185, 542-547. [CrossRef]
- Mohammed A. Al-Ghazo, Ibrahim F. Ghalayini, Yousif S. Matani, Khalid M. El-Radaideh, Hazim I. Haddad. 2010. The risk of bacteriuria and ureteric stent colonization in immune-compromised patients with double J stent insertion. *International Urology* and Nephrology 42, 343-347. [CrossRef]
- Nadya M. Cinman, Sero Andonian, Arthur D. Smith. 2010. Lasers in percutaneous renal procedures. World Journal of Urology 28, 135-142. [CrossRef]
- Petros Sountoulides, Nikolaos Pardalidis, Nikolaos Sofikitis. 2010. Endourologic Management of Malignant Ureteral Obstruction: Indications, Results, and Quality-of-Life Issues. *Journal of Endourology* 24:1, 129-142. [Abstract] [Full Text PDF] [Full Text PDF with Links]
- Héctor L. López-Huertas, Anthony J. Polcari, Cory M. Hugen, Ahmer V. Farooq, Thomas M.T. Turk. 2010. A Novel Technique for the Removal of Minimally Encrusted Ureteral Stents. *Journal of Endourology* 24:1, 9-11. [Abstract] [Full Text PDF] [Full Text PDF with Links]
- 22. Matthew J Aungst, Christine LG Sears, John R Fischer. 2009. Ureteral stents and retrograde studies: a primer for the gynecologist. *Current Opinion in Obstetrics and Gynecology* **21**, 434-441. [CrossRef]

- 23. B.K. Somani, A. Todd, S. Bramwell. 2009. Reply by the Authors. Urology 73, 445-446. [CrossRef]
- 24. Bhaskar K. Somani, Alastair Todd, Steve Bramwell. 2008. Successful Management of an "Overlooked" Ureteral Stent in a Transplant Kidney. *Urology* 72, 1012. [CrossRef]